



RegeneLink® Amniotic Membrane Allograft

A Case Study

Injury Type: Ankle pain with synovitis, Peroneus brevis split tear with chronic pain, mild lateral ankle ligament laxity with inversion, tear of superior peroneal retinaculum



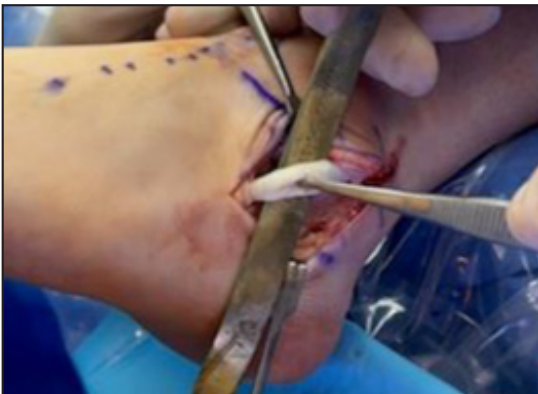

Peroneus Brevis Tendon Prior to Repair



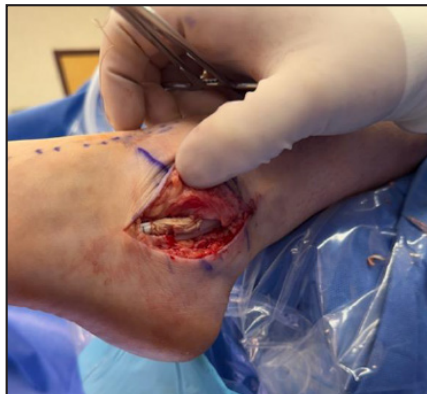

Peroneus Brevis Tendon Following Repair and Graft Application



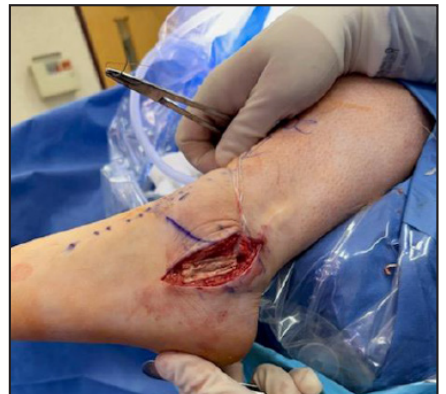

Successful use as a protective barrier with a post implant two week outcome of reported pain score decrease from 7 to 2 (out of 10).