



## RegeneLink® Amniotic Membrane Allograft A Case Study

**Venous leg ulcer with a non-healing wound for 8 months**  
**Full closure observed post 3 applications after 4 weeks**



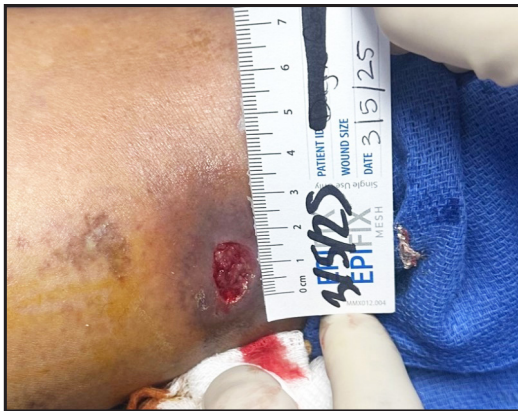

**Week 0:**  
Initial Wound



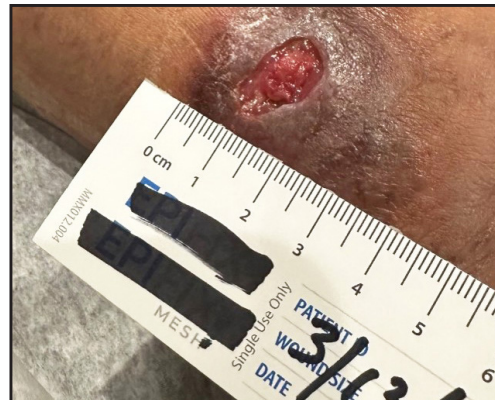

**Week 1:**  
Post 1 Application (60% Reduction)



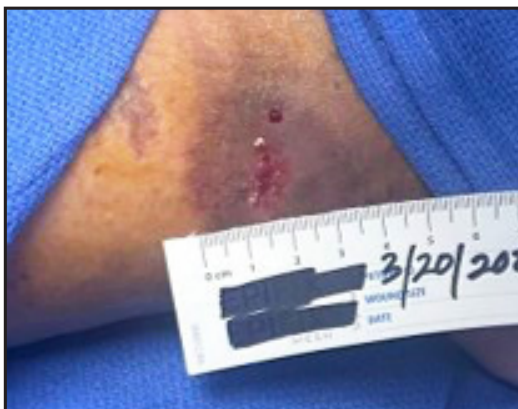

**Week 2:**  
Post 2 Applications (94% Reduction)



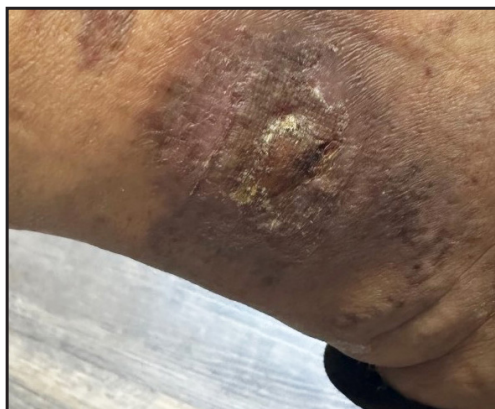

**Week 4:**  
Post 3 Application (Fully Closed)